

Management Of Open Apex & Discoloured Teeth Followed By Management Of Proclined Maxillary Anterior Teeth - A Case Report.



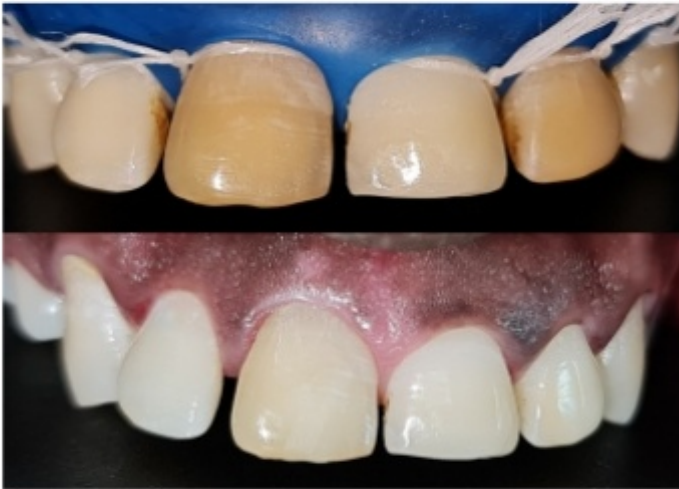

Presented by - Dr. Ronit Shinde

Guided by - Dr. Pradeep Shetty

