

MIDLINE DIASTEMA CLOSURE WITH DIRECT COMPOSITE RESIN





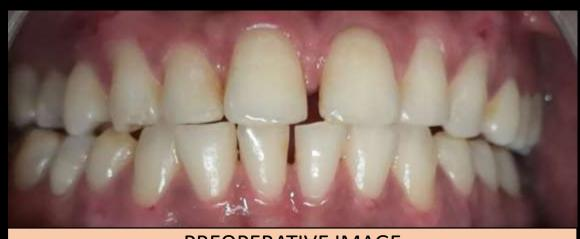

PREOPERATIVE IMAGE







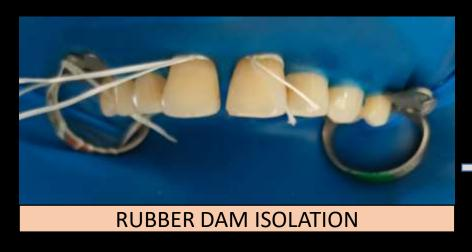

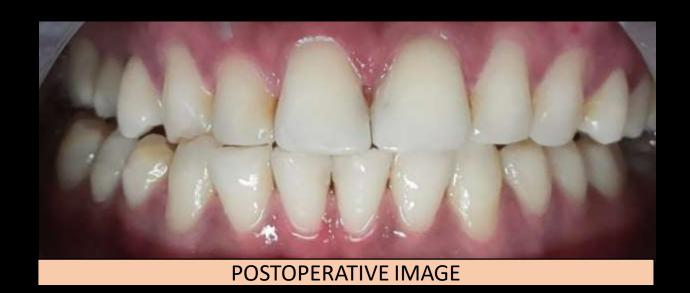

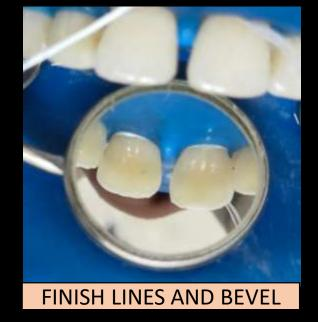

<u>CASE BY</u>: DR. PRAKRITI JAGGI (PG IIND YEAR) <u>GUIDED BY</u>: DR. ANITA B. TANDALE