# **NANCE PALATAL ARCH SPACE MAINTAINER**

DR. ANN POLACHIRAKAL THARAKAN, DEPARTMENT OF PEDODONTICS AND PREVENTIVE DENTISTRY

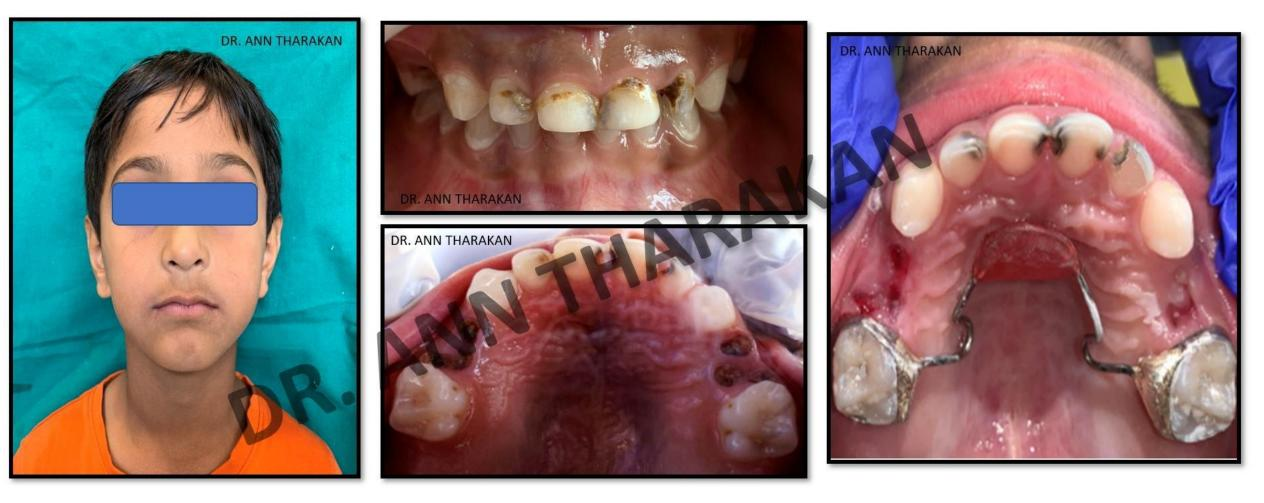

# **LINGUAL ARCH SPACE MAINTAINER**

DPU DR. ANN POLACHIRAKAL THARAKAN, DEPARTMENT OF PEDODONTICS AND PREVENTIVE DENTISTRY

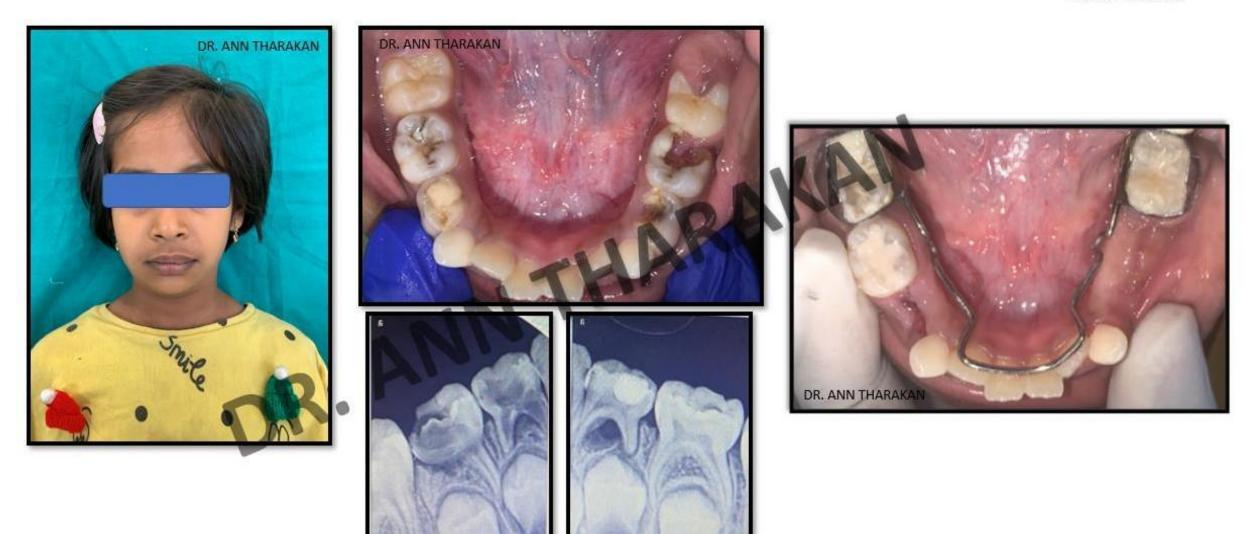

# **LINGUAL ARCH SPACE MAINTAINER**

DR. ANN POLACHIRAKAL THARAKAN, DEPARTMENT OF PEDODONTICS AND PREVENTIVE DENTISTRY

DPU

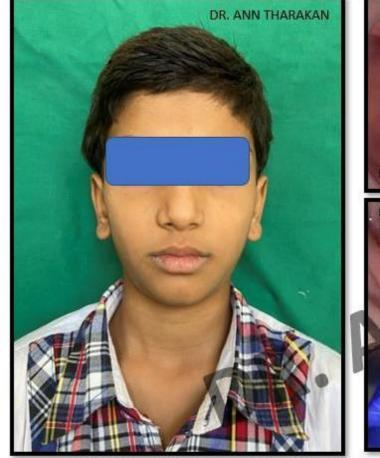

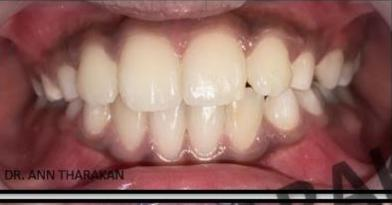

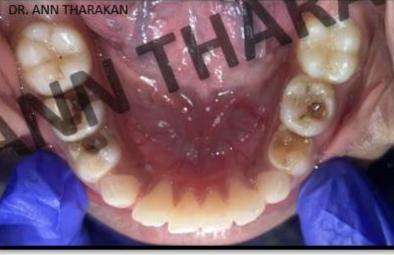

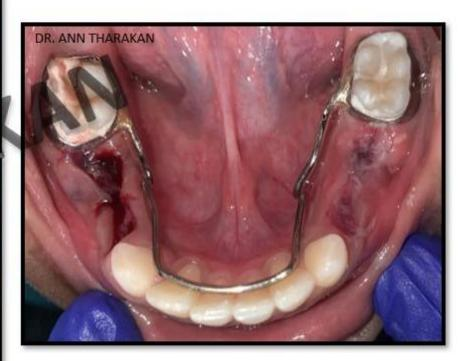



## **Management of Childhood Bruxism**

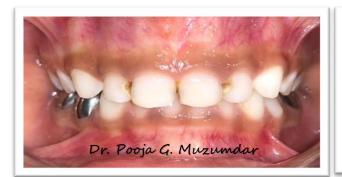

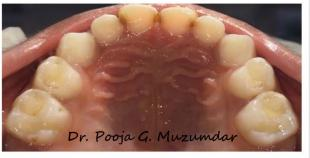

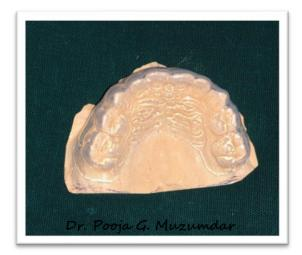

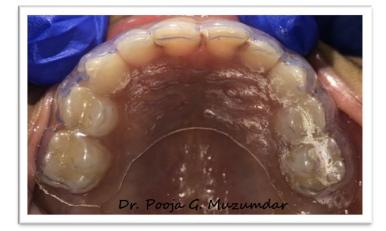

- <u>Pooja Girish Muzumdar</u> Department of Pedodontics and Preventive Dentistry

#### MANAGEMENT OF ANTERIOR TEETH FRACTURE WITH COMPOSITE BUILD UP



Dr. Rashmi Agarwal PG Student Department of Pediatric and Preventive Dentistry, Dr. D Y Patil Vidyapeeth, Pune

Pre-operative

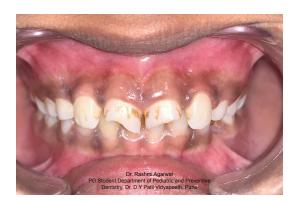

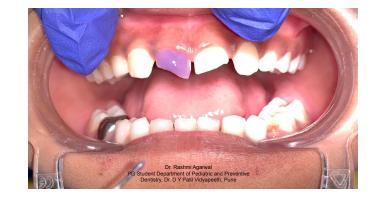

Post-operative

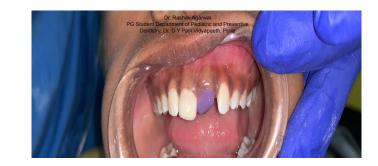

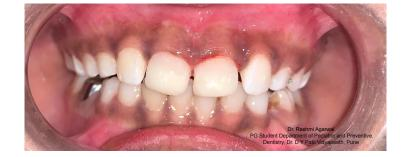

#### FULL MOUTH REHABILITATION OF ECC WITH STRIP CROWNS AND NANCE PALATAL SPACE MAINTAINER



Dr. Rashmi Agarwal PG Student Department of Pediatric and Preventive Dentistry, Dr. D Y Patil Vidyapeeth, Pune

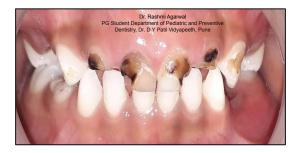

### **Pre-operative**

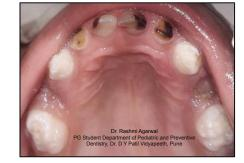

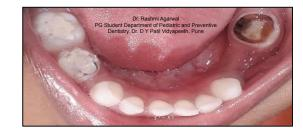

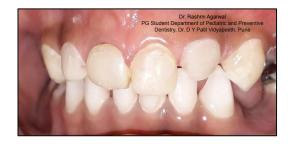

## Post-operative

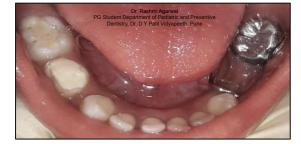

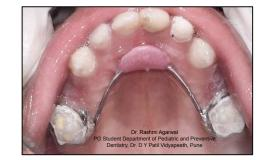

#### FULL MOUTH REHABILITATION OF ECC WITH MAXILLARY GROPER APPLIANCE



Dr. Rashmi Agarwal PG Student Department of Pediatric and Preventive Dentistry, Dr. D Y Patil Vidyapeeth, Pune

#### Pre treatment photographs

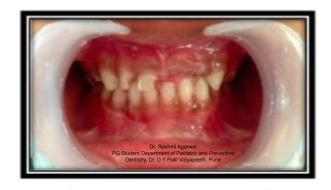

Front view

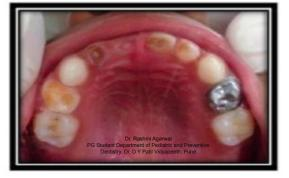

Maxillary occlusal view

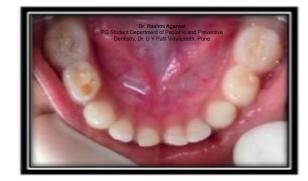

Mandibular occlusal view

#### **During treatment photographs**

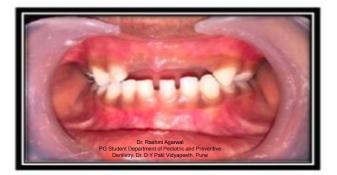

Front view after extraction of 51 61 62

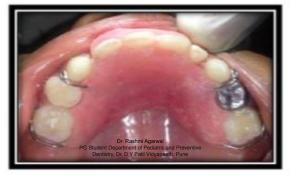

Maxillary occlusal view showing functional removable appliance



## **Excision of Mucocele using Electrocautery**

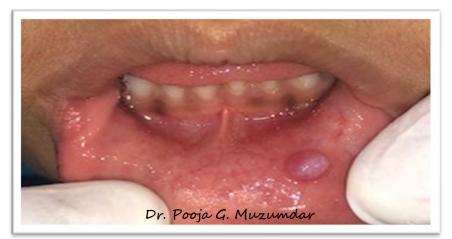

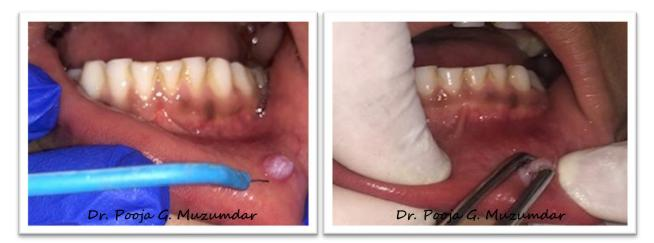

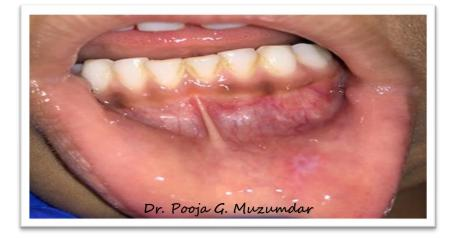

- <u>Pooja Girish Muzumdar</u> Department of Pedodontics and Preventive Dentistry



# **Dental Caries Management in a Pre-cooperative** Child using Hall's Technique

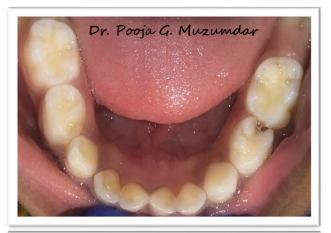

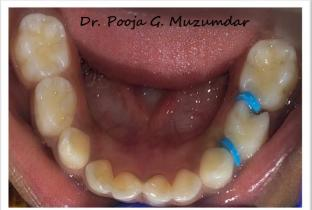

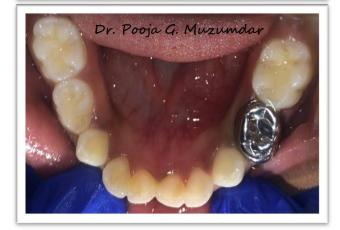

- <u>Pooja Girish Muzumdar</u> Department of Pedodontics and Preventive Dentistry

## Case: Zirconia crowns with 51 61



Dr.Rachna Mulani Dept of Pedodontics and Preventive Dentistry

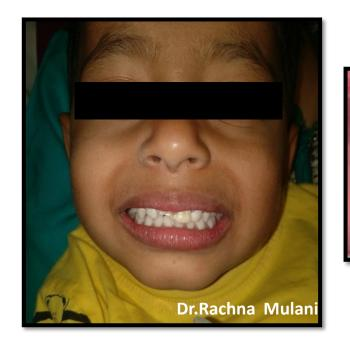

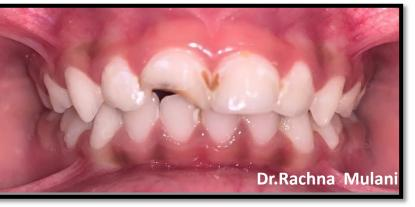

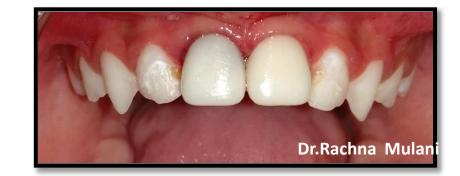

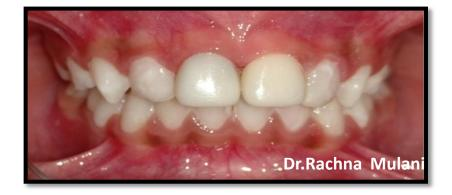

## Case: Operculectomy



Dr.Rachna Mulani Dept of Pedodontics and Preventive Dentistry

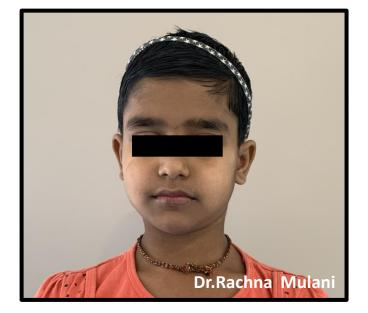

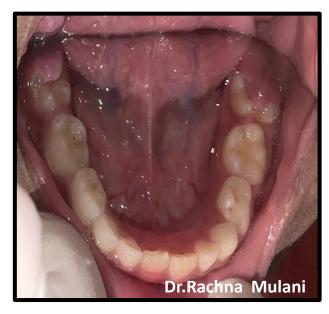

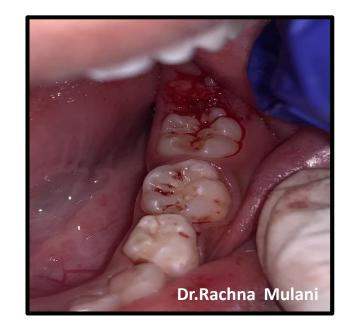

## Case: Management of Ankyloglossia



Dr.Rachna Mulani Dept of Pedodontics and Preventive Dentistry

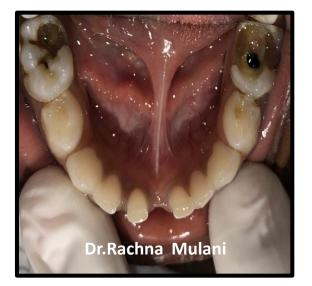

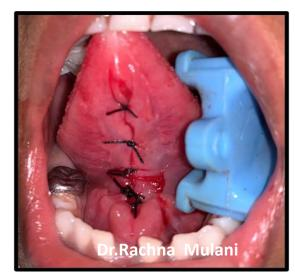

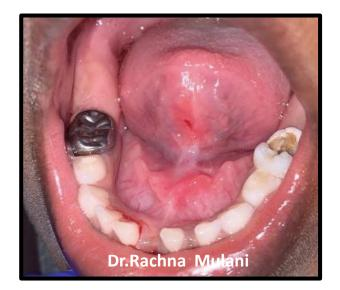

#### Management of trauma to young permanent incisor by apexification

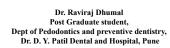

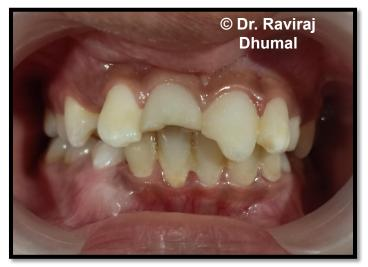

## **PRE-OPERATIVE**

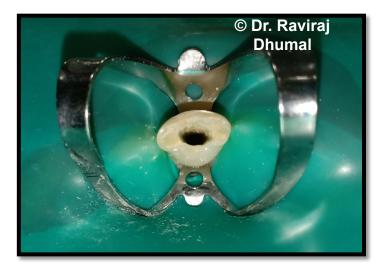

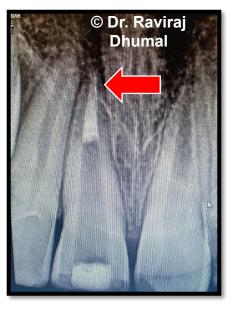

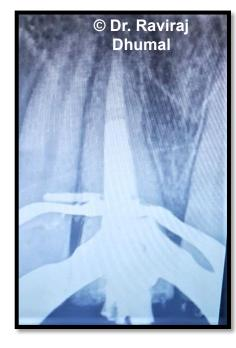

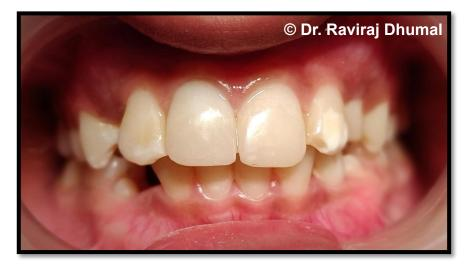

#### **POST-OPERATIVE**

#### SPACE MANAGEMENT USING DISTAL SHOE SPACE MAINTAINER



Dr. Raviraj Dhumal Post Graduate student, Dept of Pedodontics and preventive dentistry, Dr. D. Y. Patil Dental and Hospital, Pune

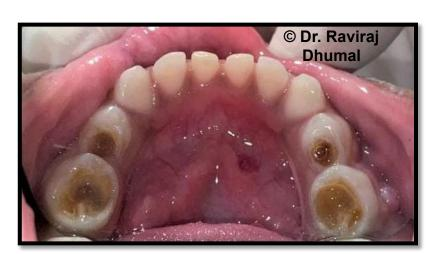

**PRE-OPERATIVE** 

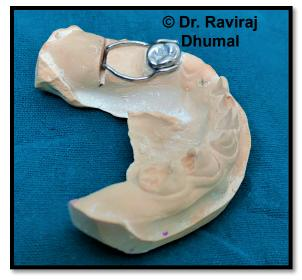

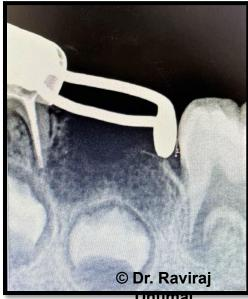

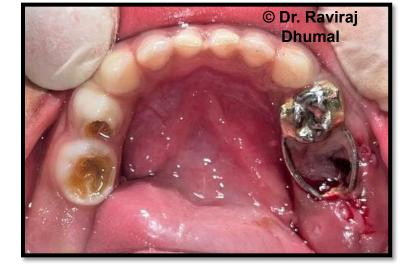

**POST-OPERATIVE** 

Dnumai

#### SPACE MANAGEMENT USING MODIFIED DISTAL SHOE SPACE MAINTAINER



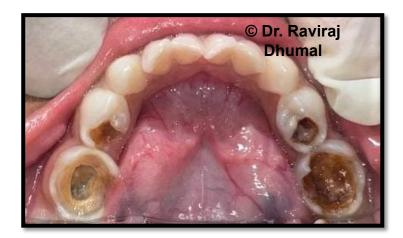

**PRE-OPERATIVE** 

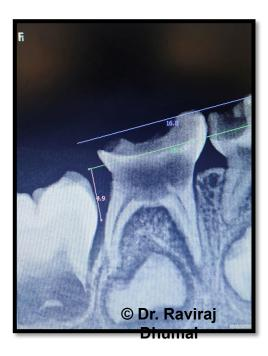

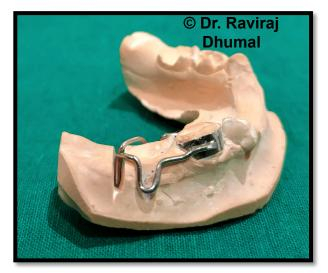

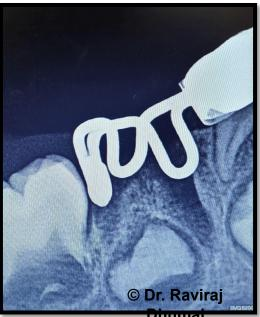

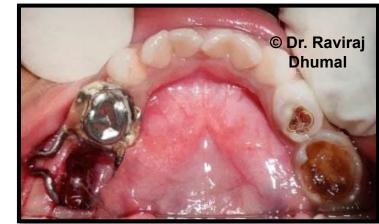

**POST-OPERATIVE** 

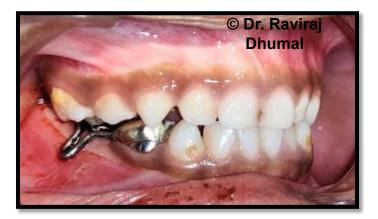

Diuna

#### SPACE MANAGEMENT USING BILATERAL BAND AND LOOP SPACE MAINTAINER



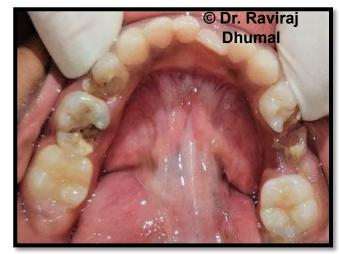

**PRE-OPERATIVE** 

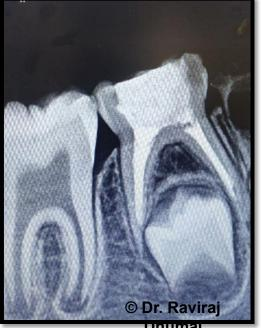

Dnumai

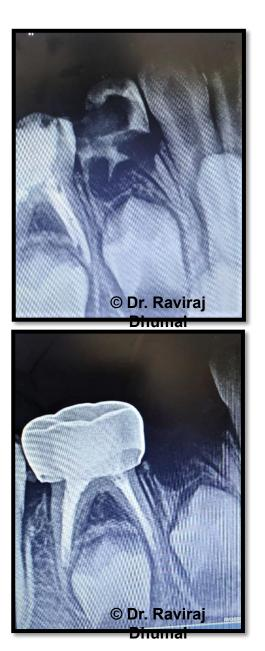

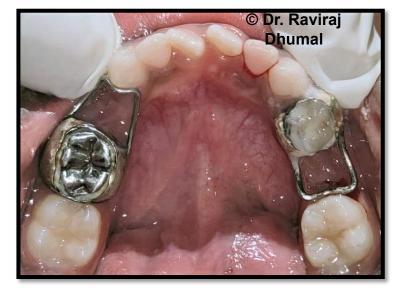

**POST-OPERATIVE** 

#### MANAGEMENT OF TONGUE TIE BY FRENECTOMY



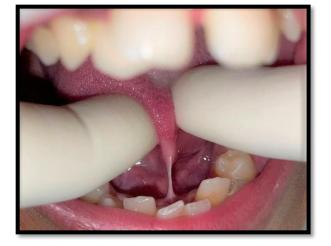

## PRE-OPERATIVE

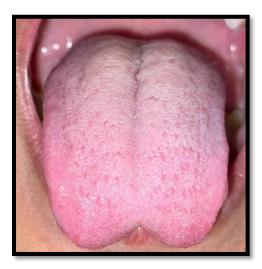

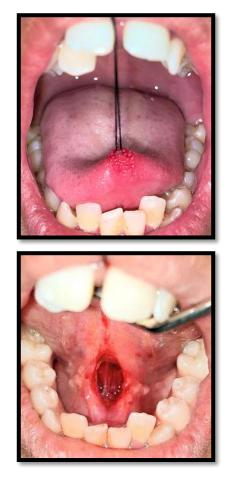

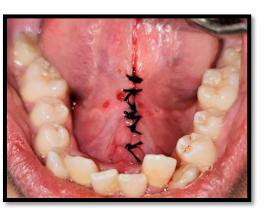

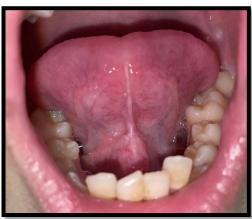

## POST-OPERATIVE

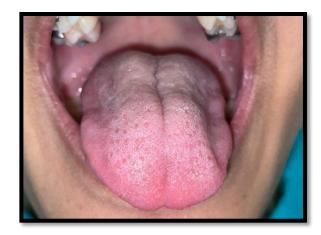

## Management of mucocele by surgical incision



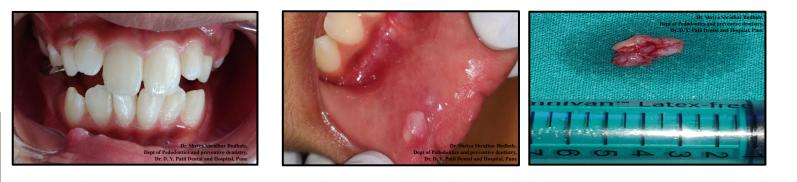

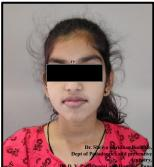

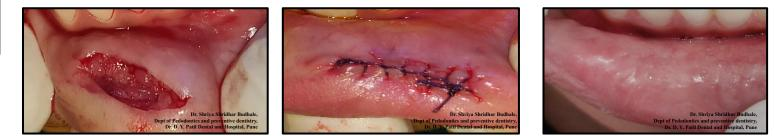

## Management Of Mandibular Deciduous 2<sup>nd</sup> Molars With Missing Succedaneous Permanent Teeth





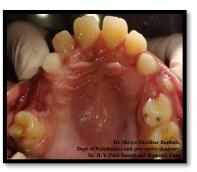

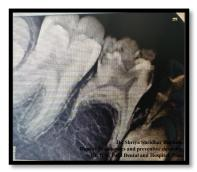

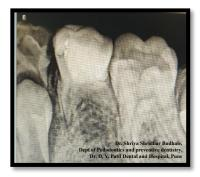

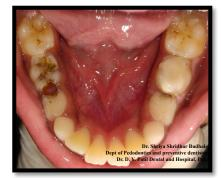

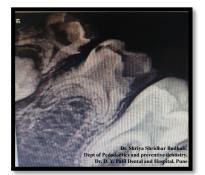

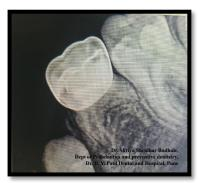

Management Of Trauma To Young Anterior Permanent Tooth





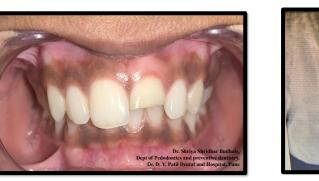

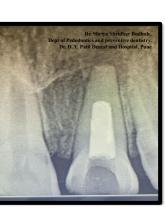

D. Y. Patil Dental and Hospital, P



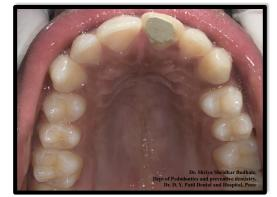

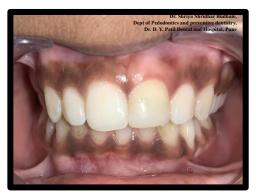



#### Management Of Anterior Single Tooth Crossbite

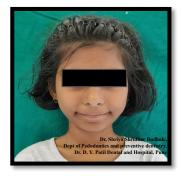

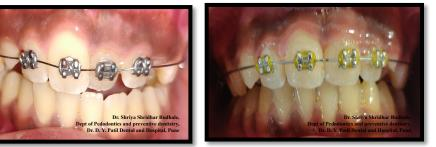

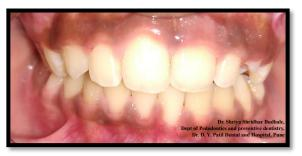

Dr. Shriya Shridhar Budhale ept of Pedodontics and preventive dentistry Dr. D. Y. Patil Dental and Hospital, Pun



