**RADICULAR CYST**

P.G. Student: Dr. Lavanya Pasalkar Guided by: Dr. Mahesh Chavan



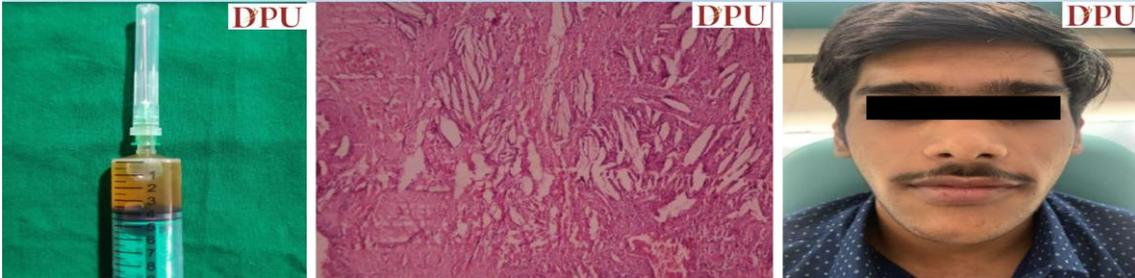

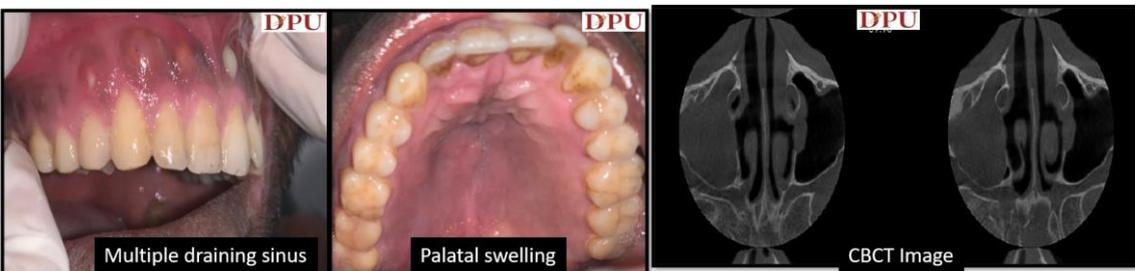

**Rhino-orbital-maxillary  
Mucormycosis**  
PG Student: Dr Sayali Lokhande  
Guided By: Dr Mahesh Chavan



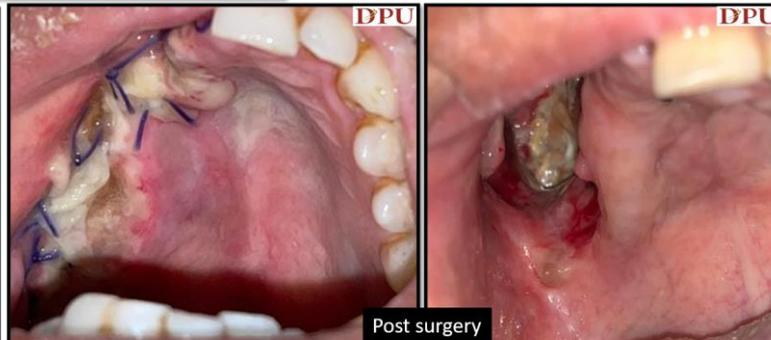

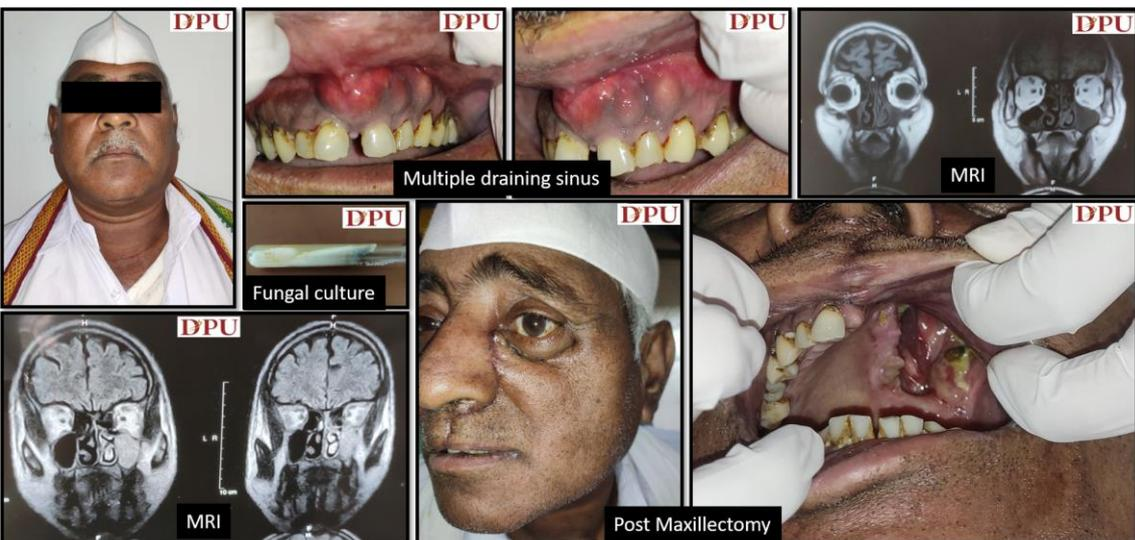

**Rhino-Maxillary-Orbital Mucormycosis**

PG Student: Dr Trupti V Gaikwad Guided By: Dr Anuj P. Maini

**Pseudo-membranous candidiasis**  
**PG Student:**  
**Dr Trupti V. Gaikwad**  
**Guided by:**  
**Dr Anuj P. Maini**



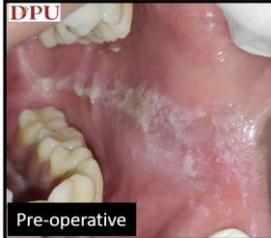

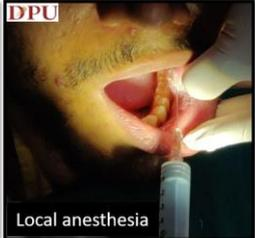

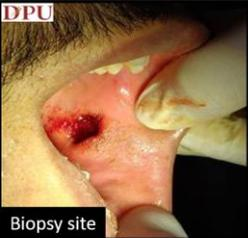

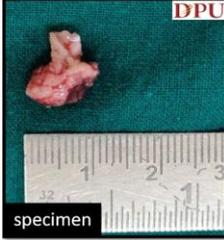

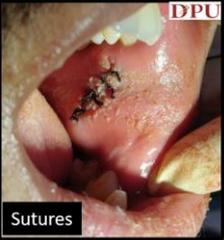

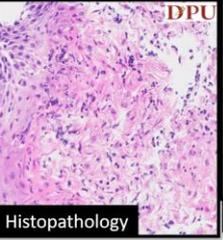

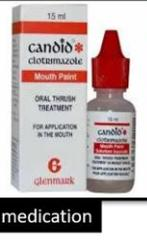

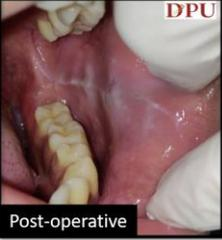

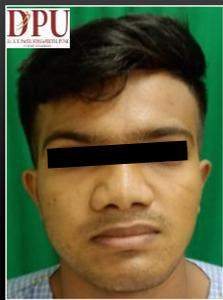

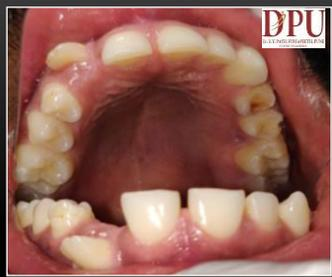

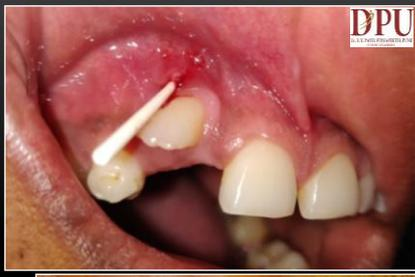

**DR. TEMGIRE SHRIYA D.**  
*Dept. Of Oral Medicine  
 Diagnosis And Radiology*  
*Guided By: Dr. Anuj P Maini*  
*Orthokeratinized Odontogenic  
 Keratocyst*

