



**DEPARTMENT OF
ORTHODONTICS &
DENTOFACIAL
ORTHOPEDICS**

*Case of constricted
maxillary arch and
increased overjet treated
orthodontically using Quad
Helix Appliance*

*Case treated by- Dr. Amruta
Sardeshpande under the Guidance of
Dr.Sachin Durkar*



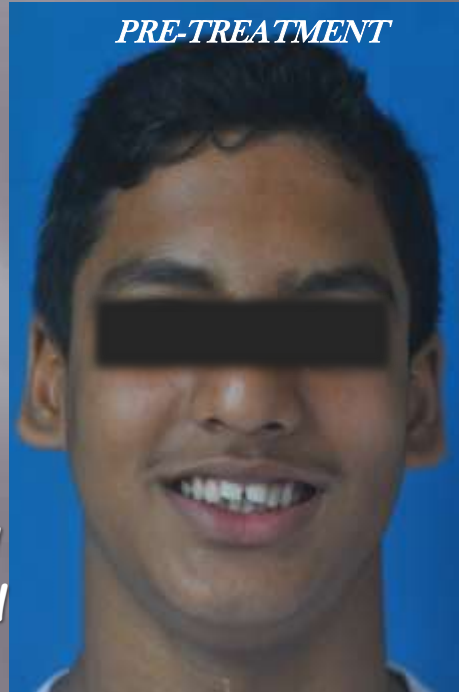

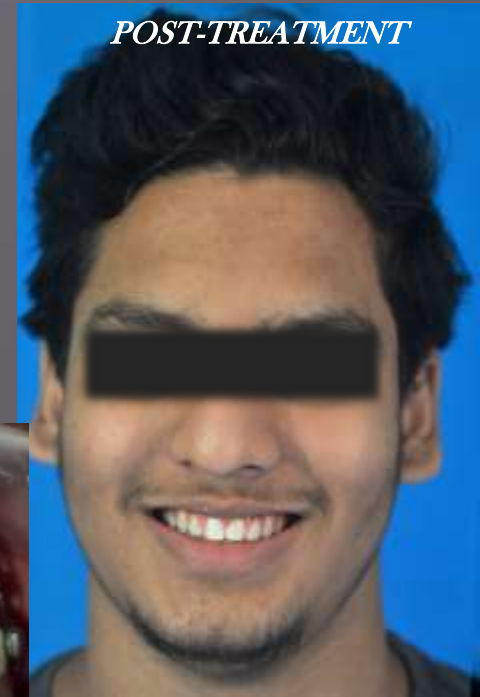

APPLIANCE IN PLACE



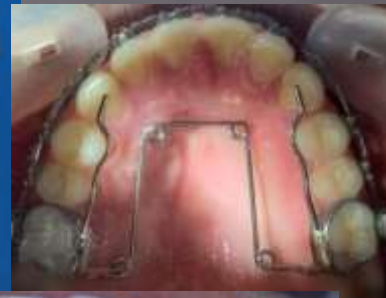

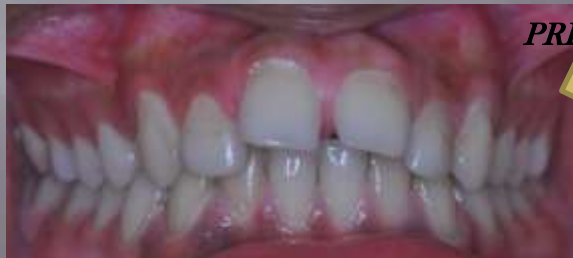

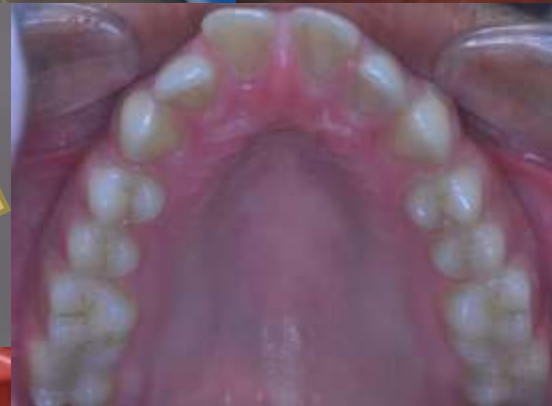

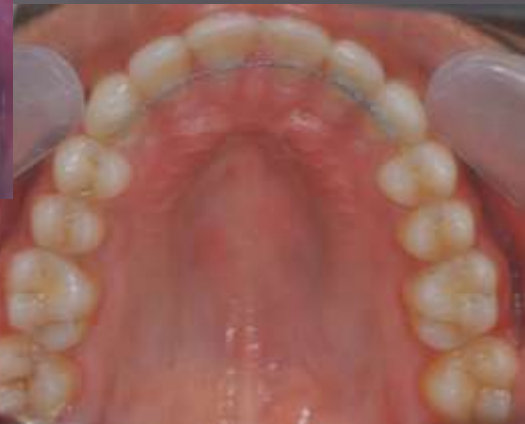

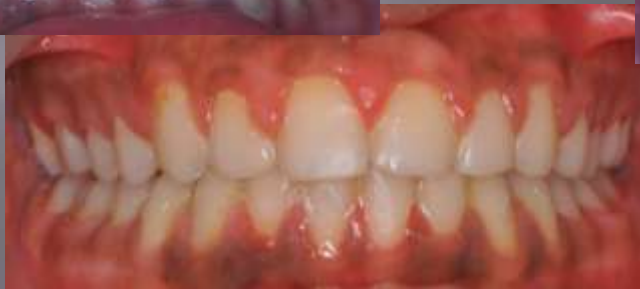

POST-TREATMENT





DEPARTMENT OF
ORTHODONTICS &
DENTOFACIAL
ORTHOPEDICS

Case of proclined anterior teeth with tongue thrusting habit treated orthodontically in an adult patient

*Case treated by- Dr. Sanjam Oswal
under the Guidance of
Dr.Sonali Deshmukh*

