

DEPARTMENT OF
ORTHODONTICS &
DENTOFACIAL ORTHOPEDICS

**Case of Posterior
crossbite in adult
treated using mini-
implant assisted rapid
palatal expansion**

*By- Dr. Vanita Bajaj under the Guidance of
Dr.Sonali .V.Deshmukh*

PRE-TREATMENT



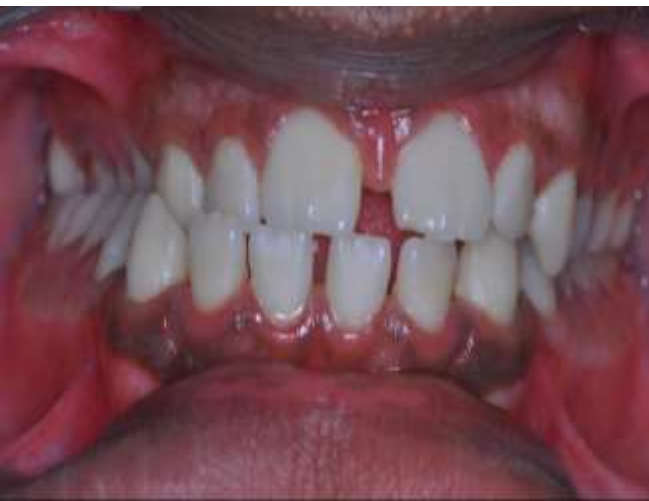

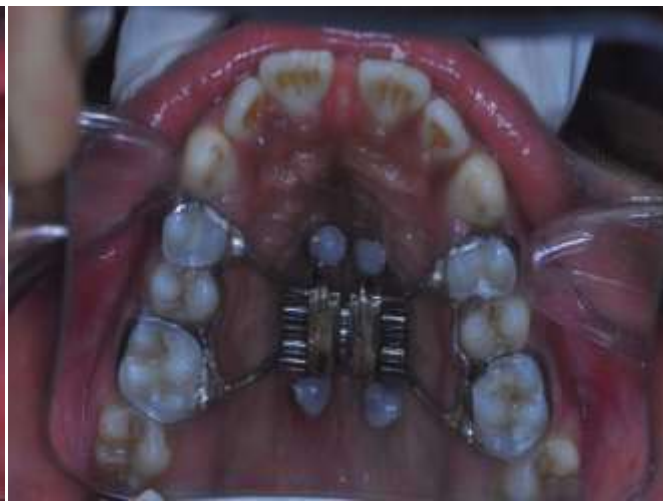

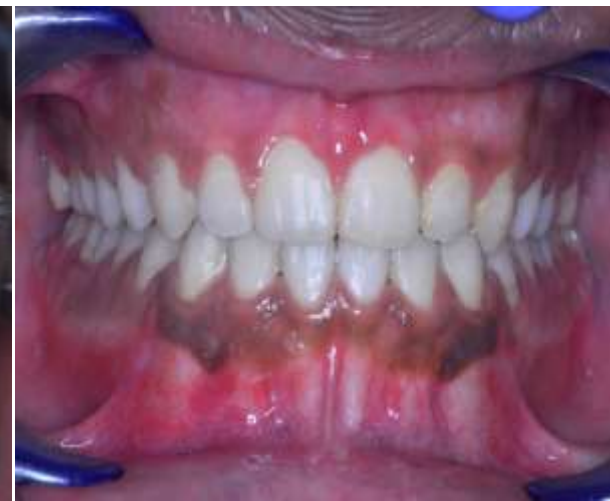

POST-TREATMENT



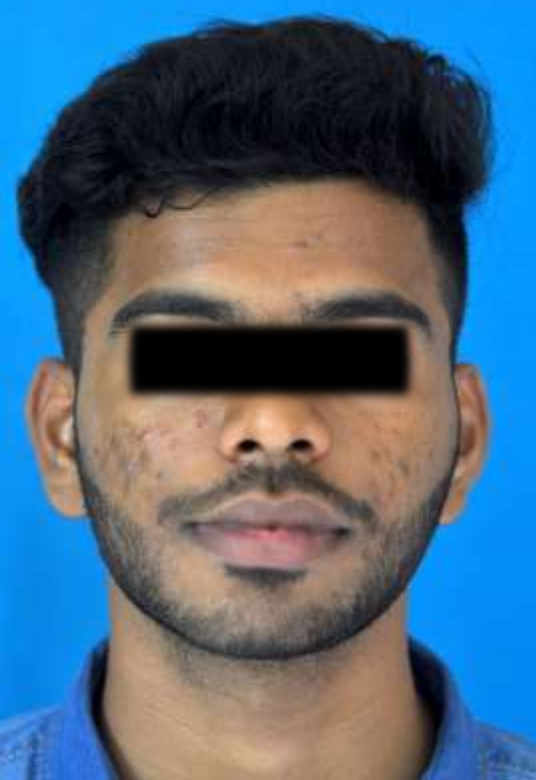

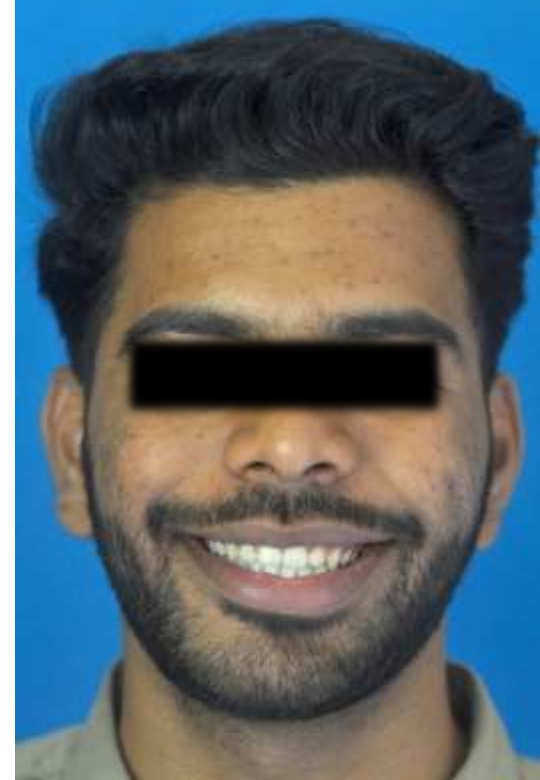

PRE-TREATMENT

POST-TREATMENT



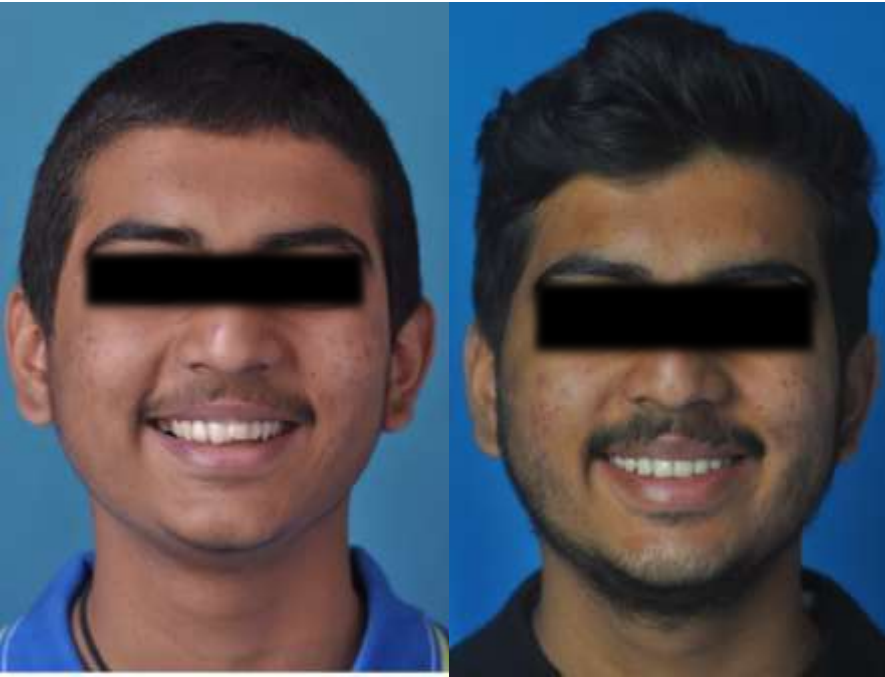

DPU
Dr. D. Y. Patil Vidyapeeth, Pune
(Deemed to be University)

**DEPARTMENT OF ORTHODONTICS &
DENTOFACIAL ORTHOPEDICS**

Case of skeletal class II malocclusion in adolescent patient treated using modified twin block with rapid maxillary expansion (RME) for maxillary and mandibular growth

By- Dr. Sweta Bhattacharya under the Guidance of Dr.Sonali .V.Deshmukh

PRE-TREATMENT



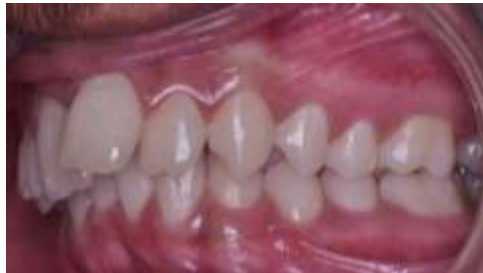

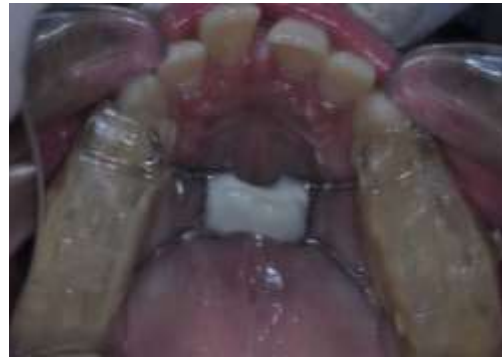

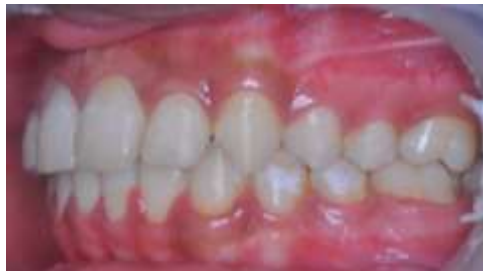

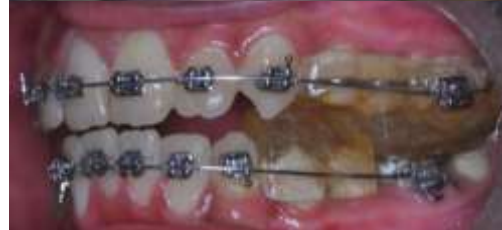

POST-TREATMENT

APPLIANCE IN PLACE



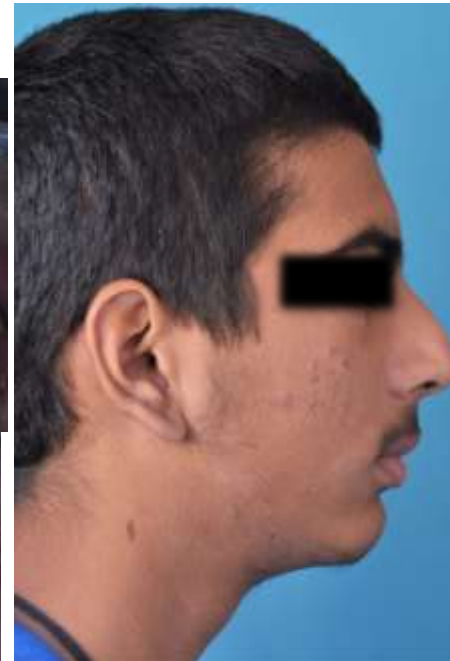

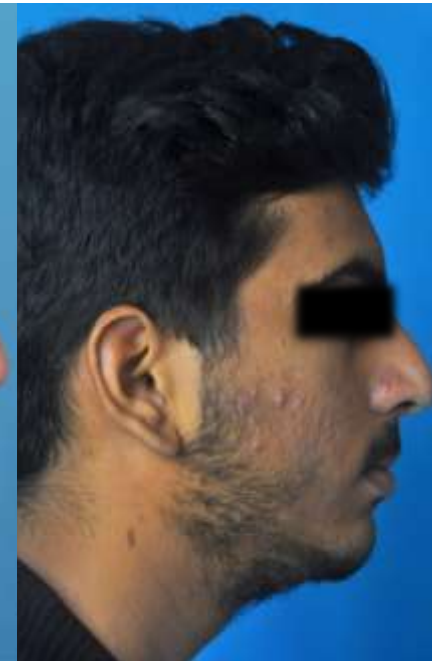

PRE-TREATMENT

POST-TREATMENT