

REHABILITATION OF COMPLETELY EDENTULOUS MAXILLARY ARCH
WITH METAL DENTURE OPPOSING CONVENTIONAL REMOVABLE
PARTIAL DENTURE IN PARTIALLY EDENTULOUS MANDIBULAR ARCH



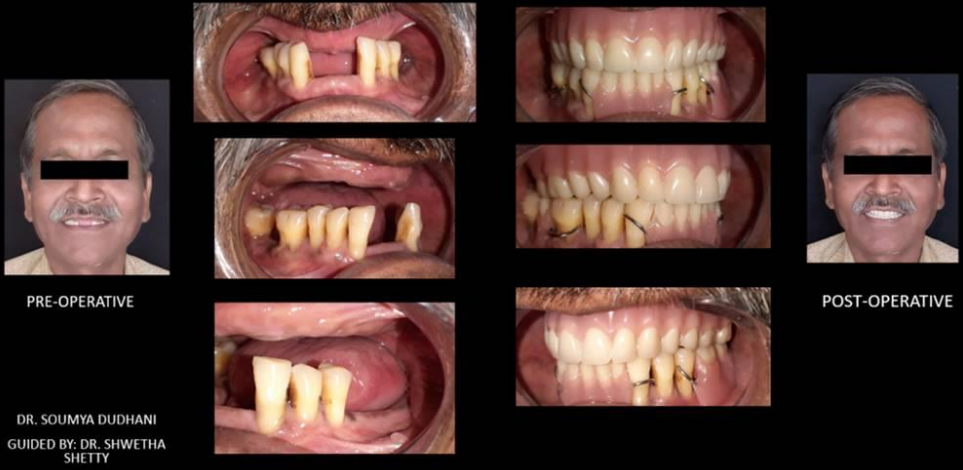

PRE-OPERATIVE

POST-OPERATIVE

DR. SOUMYA DUDHANI
GUIDED BY: DR. SHWETHA
SHETTY

REHABILITATION OF PATIENT WITH THE CUSTOM MADE
OCULAR PROSTHESIS



PRE OPERATIVE

TREATMENT

POST OPERATIVE



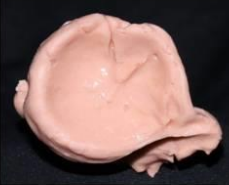

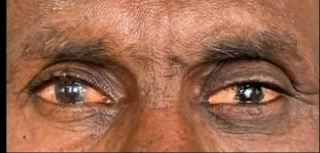

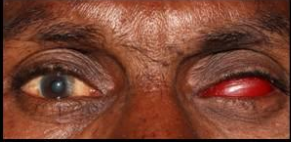

Patient Name: Bhanudas Kamble
Age: 69 years
Chief Complaint : Compromised
facial looks due to loss of the
left eye

Dr . NIKITA NARUTE
GUIDED BY : DR. DHANANJAY
GANDAGE

